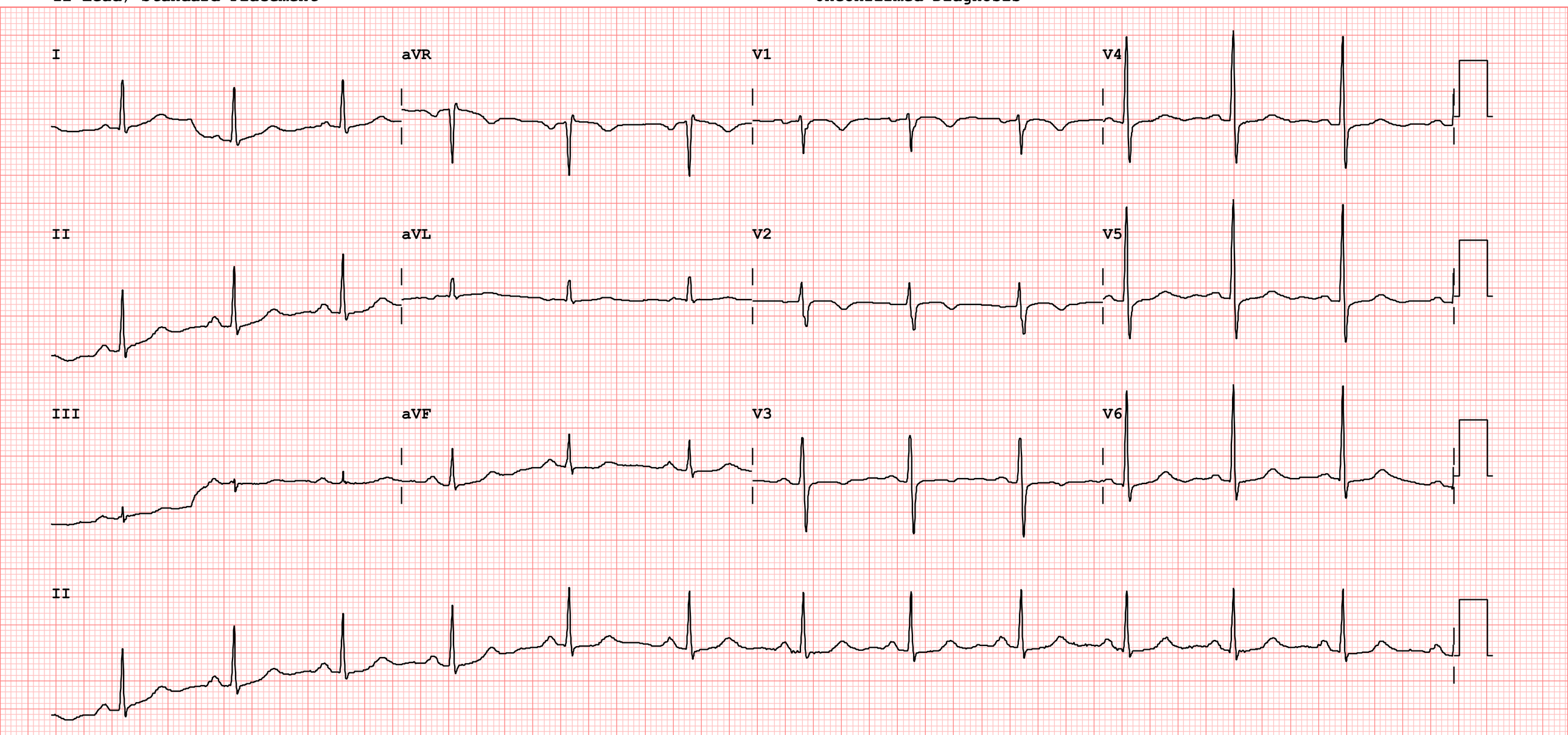
KASARLA SAMBALAXMI 09/11/2020 15:04:21

65 Years Female SRINIVASA HEART CENTRE,HNK,WGL.

Rate	76	. SINUS RHYTHM.....normal P axis, V-rate 50- 99
RR	789	. BORDERLINE T ABNORMALITIES, ANTERIOR LEADS.....T flat or neg, V2-V4
PR	166	. BORDERLINE PROLONGED QT INTERVAL.....QTc >485mS
QRSD	86	. BASELINE WANDER IN LEAD(S) II,III,aVR,aVF,V1,V2,V3,V4,V6
QT	434	
QTcB	489	
QTcF	470	
--AXIS--		
P	62	
QRS	37	
T	46	

- BORDERLINE ECG -

12 Lead; Standard Placement Unconfirmed Diagnosis



Device: Speed: 25 mm/sec Limb: 10 mm/mV Chest: 10.0 mm/mV F 60~ 0.15-150 Hz 100B CL P?